

skull



neck/spine



right humerus



scapula and  
clavicle



left radius and ulna



right radius and ulna



right  
hand

left hand

left and right feet

ribcage



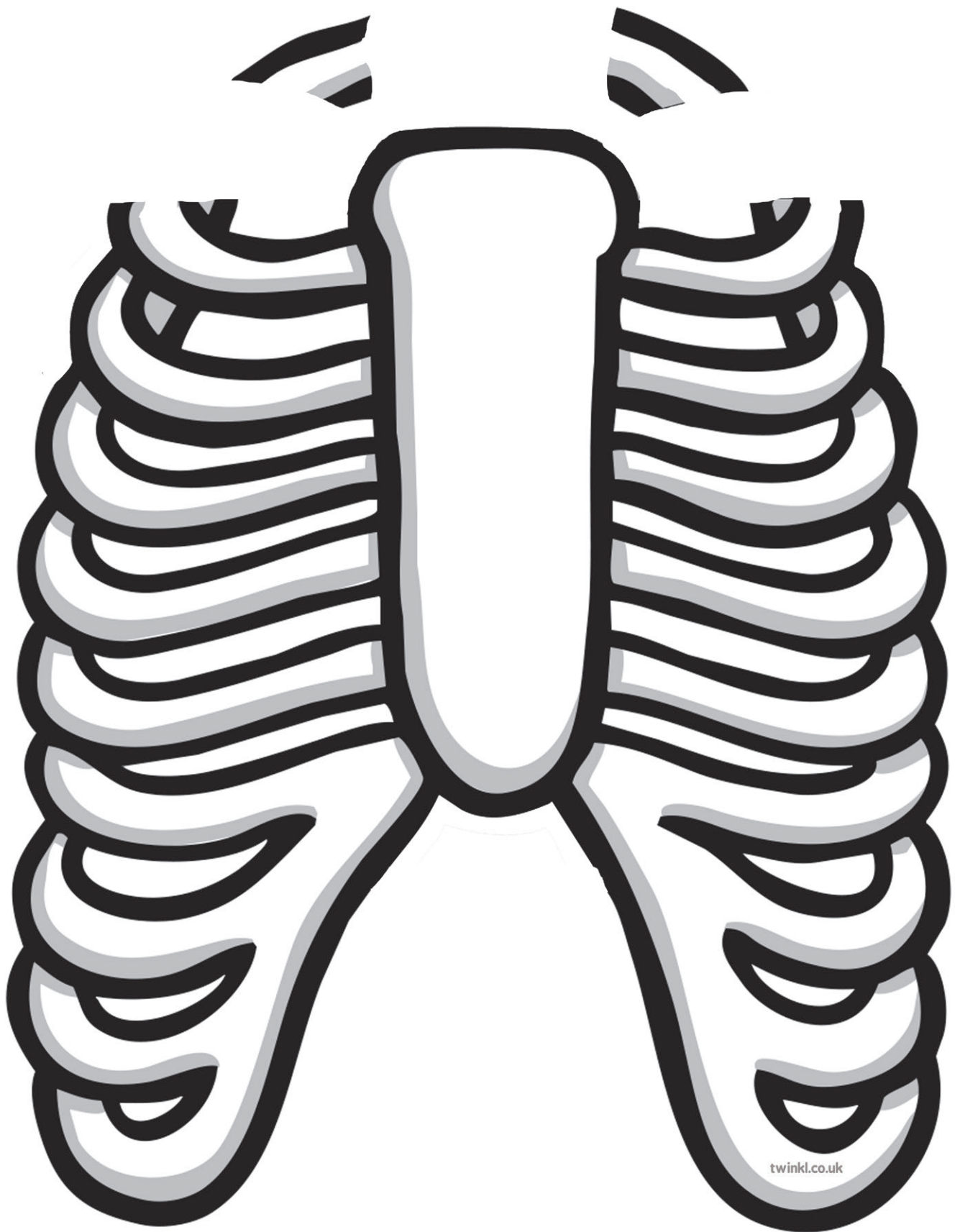

vertebra

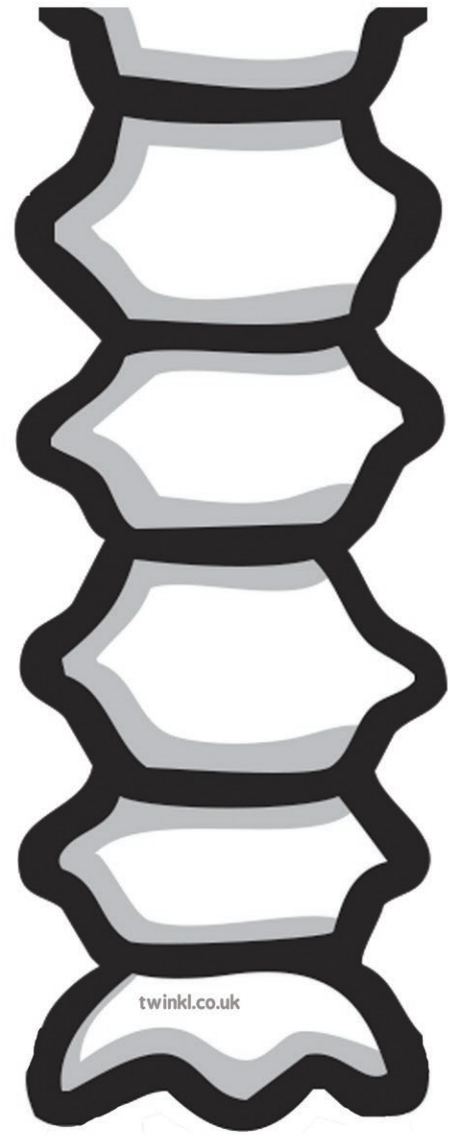

left humerus

# left and right femur



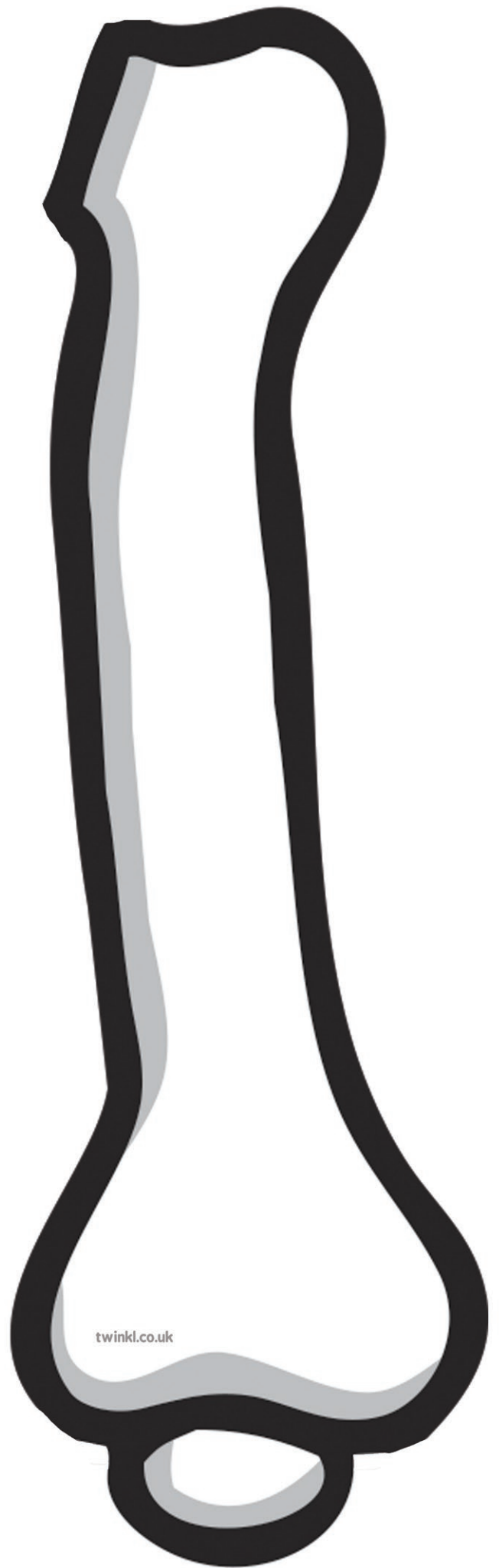

pelvis



# right and left tibia and fibula

